



Belarus, Vitebsk, Chkalova street 68
Dr. Bazylevsky A. A. Veterinary Center
+375 29 319-61-19, +375 33 319-61-19
www.bazylevsky-vet.com

CERTIFICATE OF EYE EXAMINATION

Pet name SKY PRIDE PASKAL Studbook No. BCU 111-002933
Breed golden retriever Colour cream Date of birth 14.02.2022 Sex: M ☒ F ☐
Previous examination No ☐ Yes ☐ Date of last examination _____ Microchip/tattoo No 900215002717643
Owner's name Petrovskaya A.N.
Owner's address ul. Molodezhnaya 105-8, Novopolotsk, Belarus Owner's telephone number _____

I hereby declare that the dog submitted for examination is the one described above. I agree that the registration document should be stamped with the date of this examination and that the information obtained may be available for research purposes and may be published (deletion of these statements invalidates the certificate).

16.12.2022

Date

Owner's signature

EXAMINATION OF EYE AND ADNEXA

Mydriatic ☐ Ophthalmoscopy: Direct ☐ Indirect ☐ Biomicroscopy ☐ Other _____

Parts examined:

Adnexa

Cornea

Iris

Lens

Vitreous

Fundus

Clinically unaffected

☒

☒

☒

☒

☒

☒

Clinically affected

☐

☐

☐

☐

☐

☐

Descriptive comments

Next examination

16.12.2023



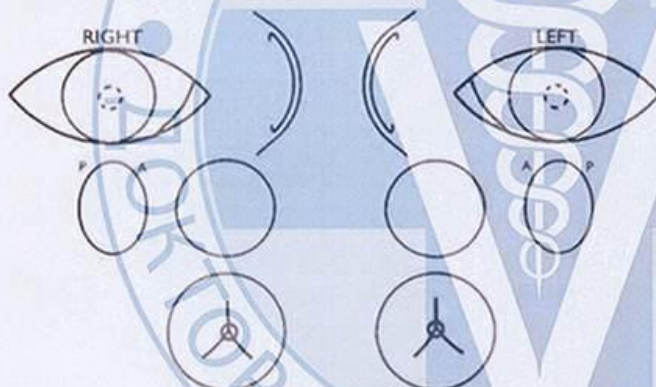

INHERITED EYE DISEASE STATUS

CONGENITAL

CEA Collie eye anomaly

- *horoidal hypoplasia*

- *coloboma*

MRD Multifocal retinal dysplasia

TRD Total retinal dysplasia

CHC Congenital hereditary cataract

PHPV Persistent hyperplastic primary vitreous

PPM Persistent pupillary membrane

G Goniodysgenesis

Unaffected

Affected

☒

☐

☒

☐

☒

☐

☒

☐

☒

☐

☒

☐

☒

☐

☒

☐

☒

☐

NON-CONGENITAL

GPRA Generalised progressive retinal atrophy

CPRA Central progressive retinal atrophy

HC Hereditary cataract

PLL Primary lens luxation

Unaffected

Affected

☒

☐

☒

☐

☒

☐

☒

☐

The age of onset of non-congenital inherited eye disease varies in different breeds and between individual dogs. It is therefore important to follow any advice given at the time of this examination with regard to the necessity for frequency of eye examination

I confirm that the scanned microchip/tattoo number matches the number on this certificate ☒

I have examined the above animal today with the results as shown

Signature

A. BAZYLEVSKY
Veterinary doctor

16.12.2022
Date



Belarus, Vitebsk, Chkalova street 68
Dr. Bazylevsky A. A. Veterinary Center
+375 29 319-61-19, +375 33 319-61-19
www.bazylevsky-vet.com

HIP-/ELBOW DYSPLASIA INTERNATIONAL CERTIFICATE

X-Rays made on: 16.12.2022

Breed: golden retriever

Name: SKY PRIDE PASKAL

Sex: ☐ Female
☒ Male

Birth date: 14.02.2022

Studbook: BCU

Registration № 111-002933

Tattoo/chip №: 900215002717643

Owner: Petrovskaya A.N.

Address: ul. Molodezhnaya 105-8, Vitebskaya obl, Novopolotsk

Classification: (circle the relevant)

HIP Right ☒ A ☐ B ☐ C ☐ D ☐ E

HIP Left ☒ A ☐ B ☐ C ☐ D ☐ E

Elbow Right ☒ 0 ☐ 1 ☐ 2 ☐ 3

Elbow Left ☒ 0 ☐ 1 ☐ 2 ☐ 3

The evaluation was made by: Alexey Bazylevsky,
DVM, HD/ED expert of Belarusian Cynological Society (F.C.I.)

The procedure has been performed according to the rules of F.C.I.

Signature

Stamp



Dr. A. Bazylevsky



CERTIFICATE OF ECHOCARDIOGRAPHY EXAMINATION

Belarus, Vitebsk, Chkalova street 68
Dr. Bazylevsky A.A. Veterinary Center
+375 33 319-61-19, +375 29 319-
6119www.bazylevsky-vet.com

Nr. 179/3964 Date: 16.12.2022

Animal name SKY PRIDE PASKAL Reg. Animal name SKY PRIDE PASKAL
Breed golden retriever Color cream Date of birth 14.02.2022
Microchip/tattoo No 900215002717643 Studbook # BCU 111-002933 Weight 32 kg Sex M ☒ F ☐
Owner's name Petrovskaya A.N. Owner's telephone number
Owner's address ul. Molodezhnaya 105-8, Novopolotsk

I hereby declare that the dog submitted for examination is the one described above. Further, I understand that this certificate is not guarantee of clearance from congenital heart disease, but rather the results of today's cardiac examination. I accept that the results of examination are public and the information obtained may be available for research purposes and utilized by the breed association(s) concerned.

16.12.2022
date

owner's signature

	Aortic	Pulmonic
stenosis	0	0
regurg.	1	1
moderate	2	2
severe	3	3
subvalv.	4	4
valv.		

	VSD	ASD
MD		TD
PDA		TT

2D-Mode:

Dia. Ao expected: 1.86 cm
Area Ao expected: 2.72 cm
Dia. Ao at the level of the fibrous ring: 1.76 cm
Dia. Ao at the level of the sinus of Valsalva: 1.91 cm
RVOT above Ao valve: 1.81 cm
RVOT above PH: 1.80 cm
Dia. PH: 1.82 cm
Area PH: 4.4 cm
RVOT under pulmonary valve: 1.81 cm
EDD LV transverse: 3.51 cm
IS LV: 0.7
Dia. MV: 2.40 cm
Area MV: 4.52 cm
Ar. MV/Ar. Ao: 1.88
EDD RV transverse: 1.6 cm
Dia. TV: 1.81 cm
Area TV: 2.57 cm
Ar. TV/Ar. MV: 0.58

Dopler:

Aorta:
Character stream: Lam.V Turb.0
Flow rate: 110 cm/sec
Changes: no V yes0
Pulmon:
Character stream: Lam.V Turb.0
Flow rate: 96 cm/sec
Changes: no V yes0
Mitral:
Character stream: Lam.V Turb.0
Flow rate: 98 cm/sec
Changes: no V yes0
Tricuspid:
Character stream: Lam.V Turb.0
Flow rate: 72 cm/sec
Changes: no V yes0

Color flow mapping:

MR: no V yes0
TR: no V yes0
AR: no V yes0
PR: no V yes0

Valvular disease:	none	V	0
DVD mitralis	Tricuspidalis	Mild	1
DVD mitralis	Tricuspidalis	Moder.	2
DVD mitralis	Tricuspidalis	Severe	3
AI	PI	PHI	

Other findings:

Judgement:

None or minimal cardiovascular changes	V	0
Mild cardiovascular changes		1
Moderate cardiovascular changes		2
Severe cardiovascular changes		3

Identity checked ☒

16.12.2022
date

Signature and stamp of examiner



СОЮЗ ОБЩЕСТВЕННЫХ ОБЪЕДИНЕНИЙ • БЕЛАРУССКОЕ КИНОЛОГИЧЕСКОЕ ОБЪЕДИНЕНИЕ
UNION OF PUBLIC ORGANIZATIONS • BELORUSSIAN CYNOLOGICAL UNION



Юный
ЧЕМПИОН БЕЛАРУСИ
BELARUS JUNIOR CHAMPION

Кличка / Name SKY PRIDE PASKAL
Порода / Breed ЗОЛОТИСТЫЙ РЕТРИВЕР
Рег. № / Reg. No BCU 111-002933
Владелец / Owner

Дата / Date 23.12.2022

